

When should I worry about a ureterocele?



Emma Parkinson

Sheffield Children's **NHS**
NHS Foundation Trust

Don't, let me worry for you.

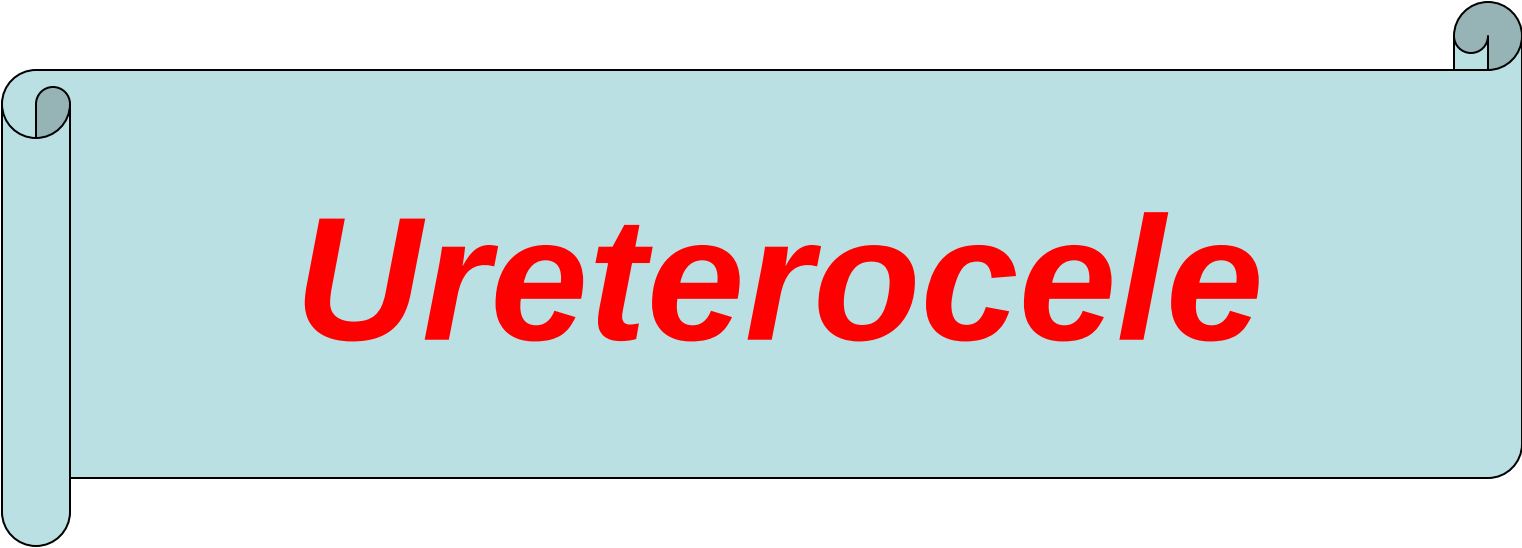

Ureterocele

What is a ureterocele?

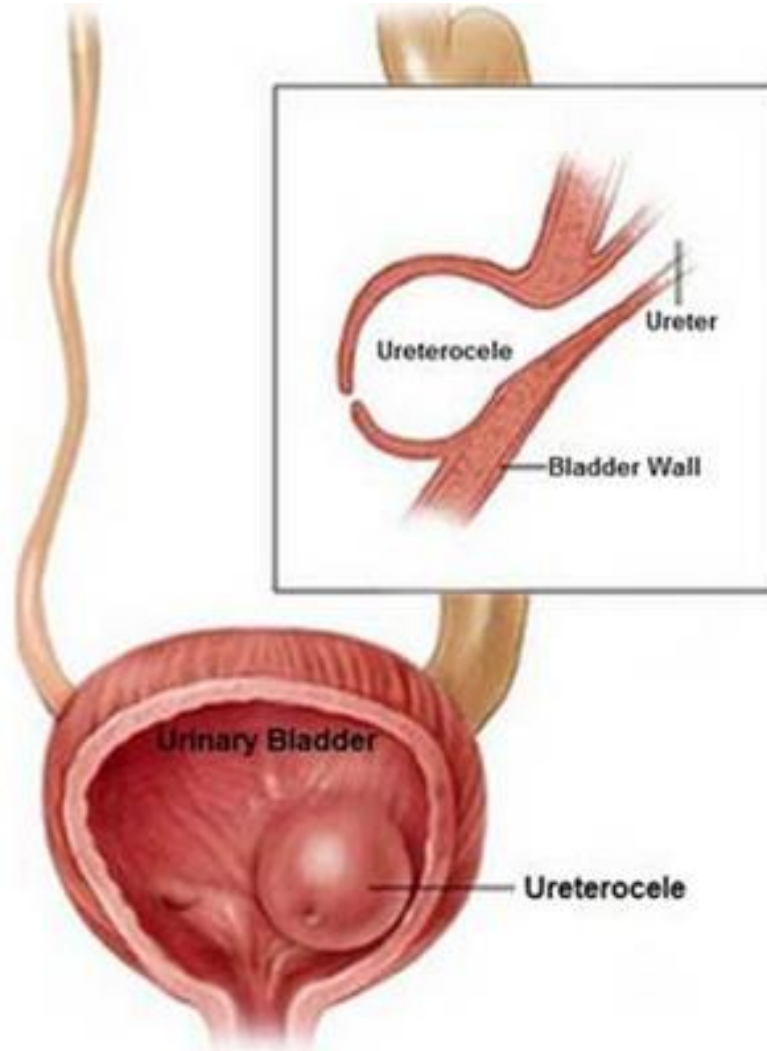

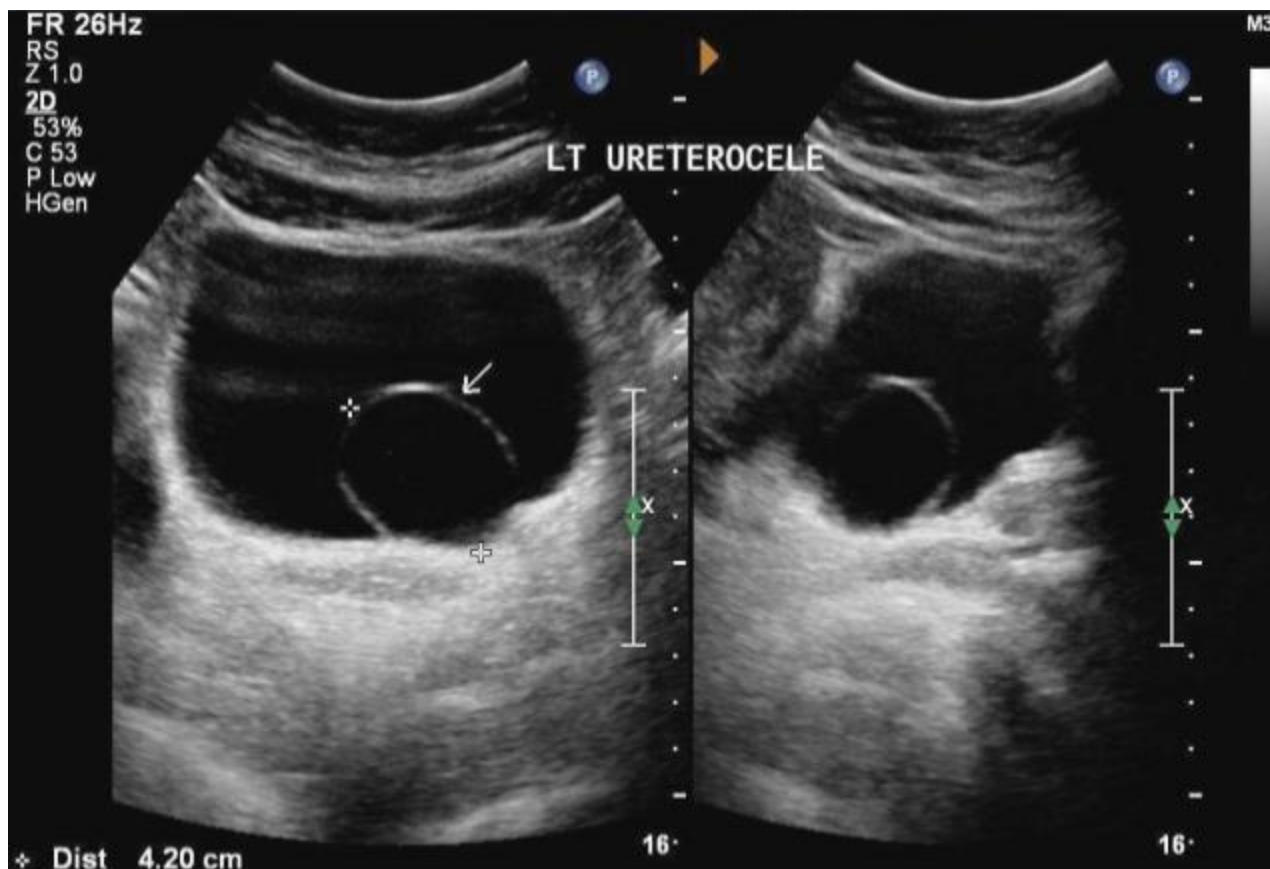

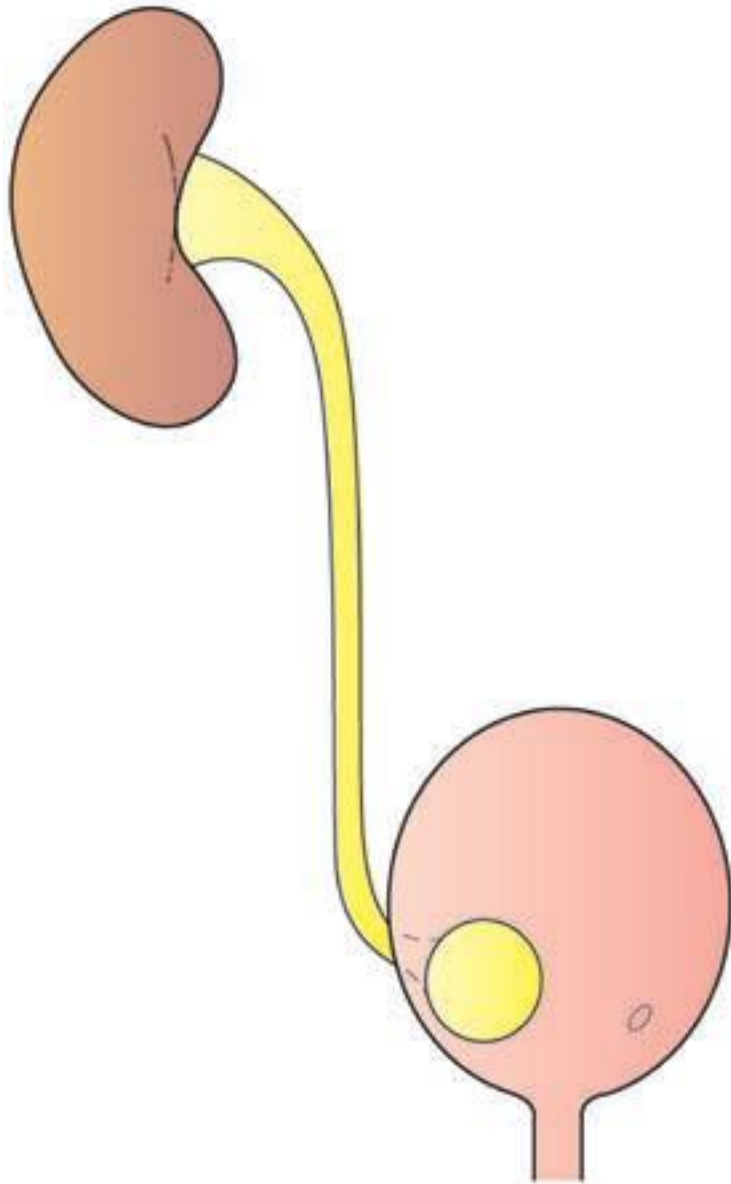

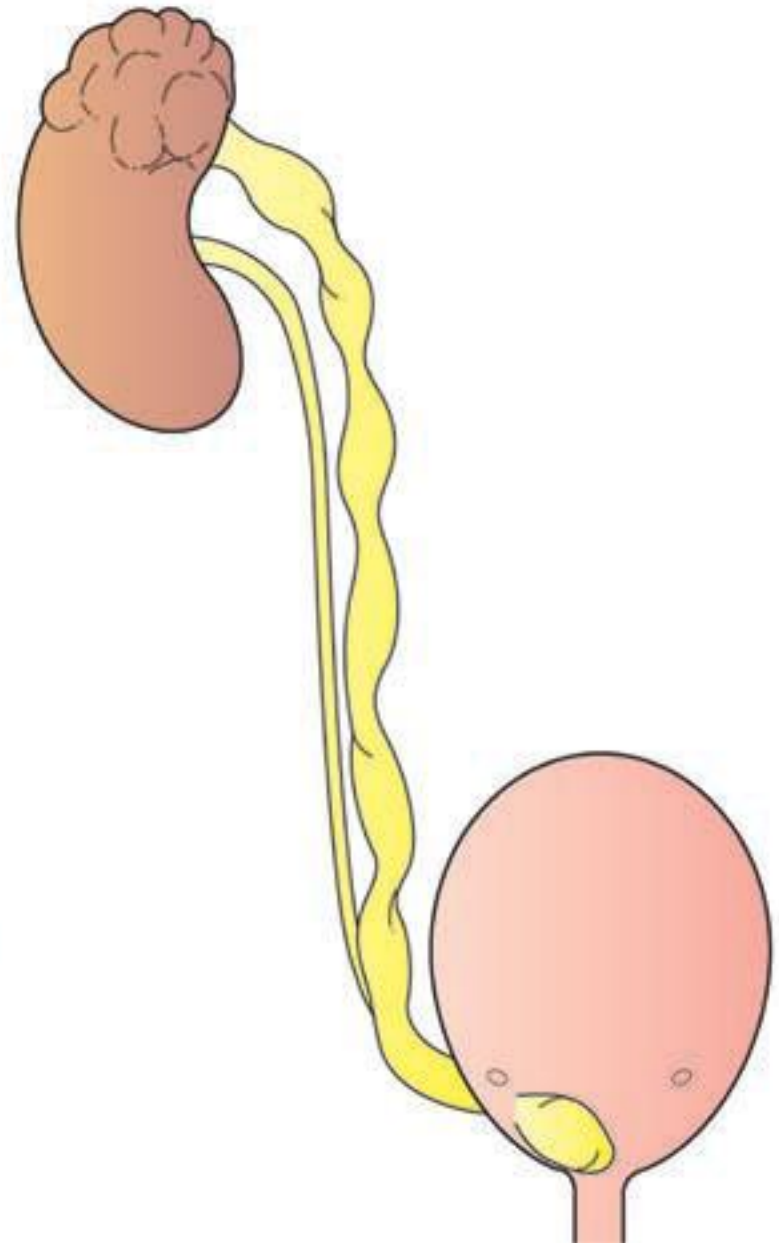

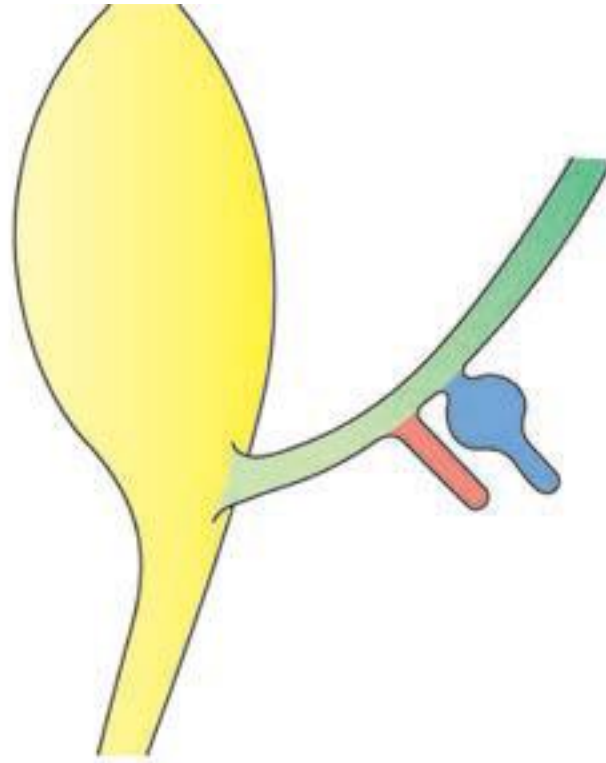

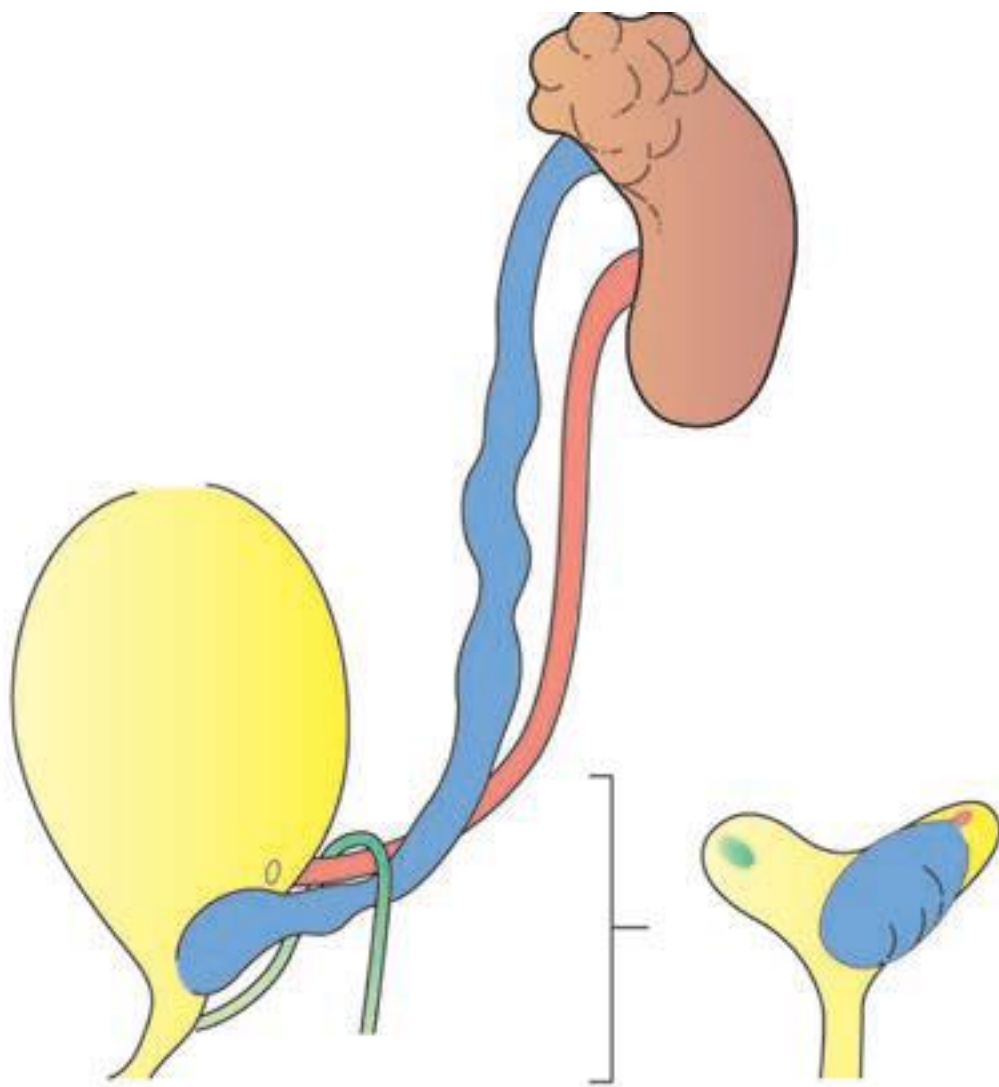

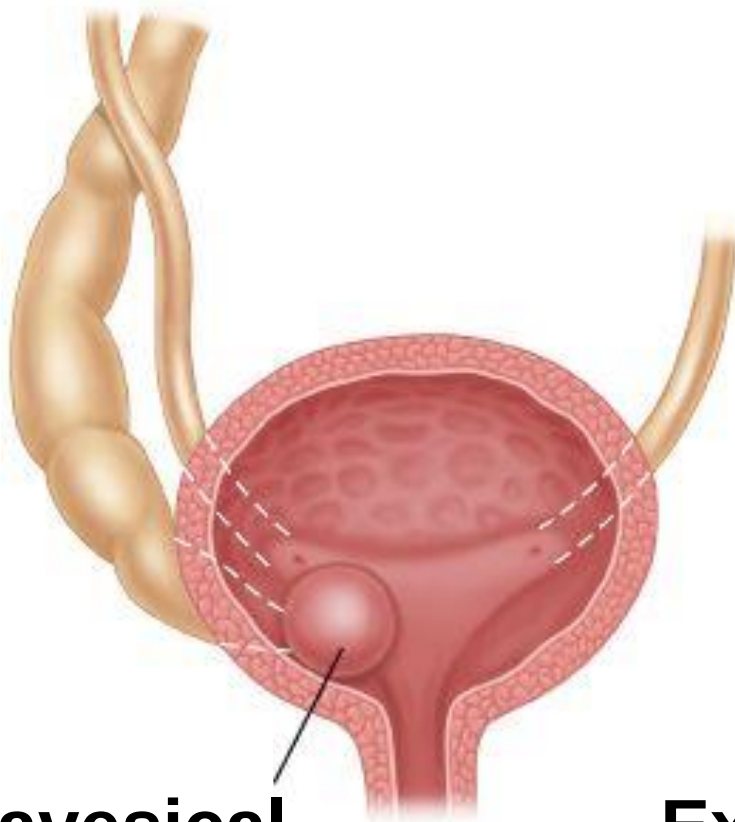

**Intravesical
ureterocele**



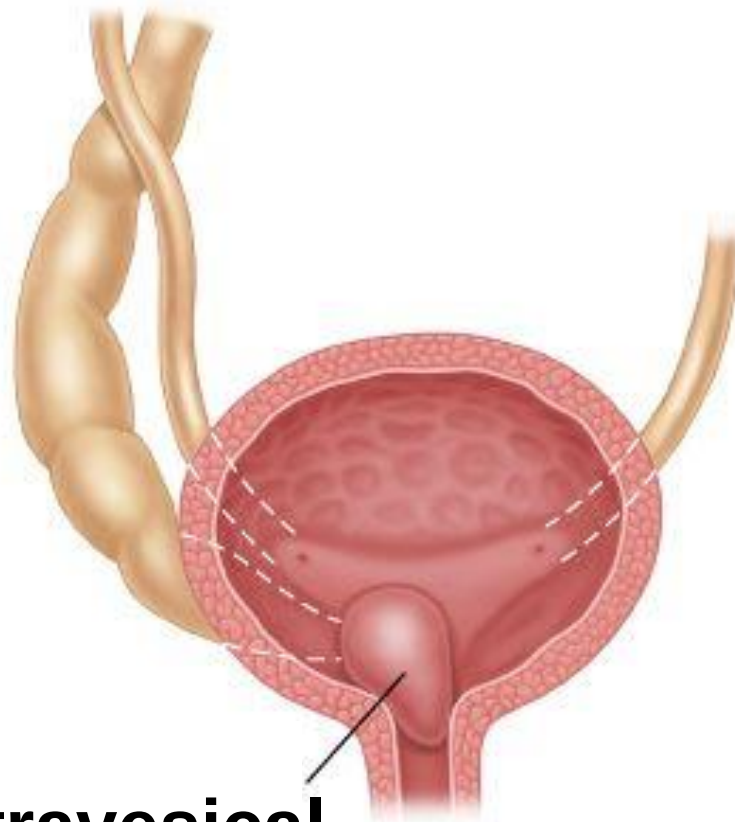

**Extravesical
ureterocele**

Sphincteric

Sphincterostenotic

Blind

Nonobstructive

Caecoureterocele

Stenotic

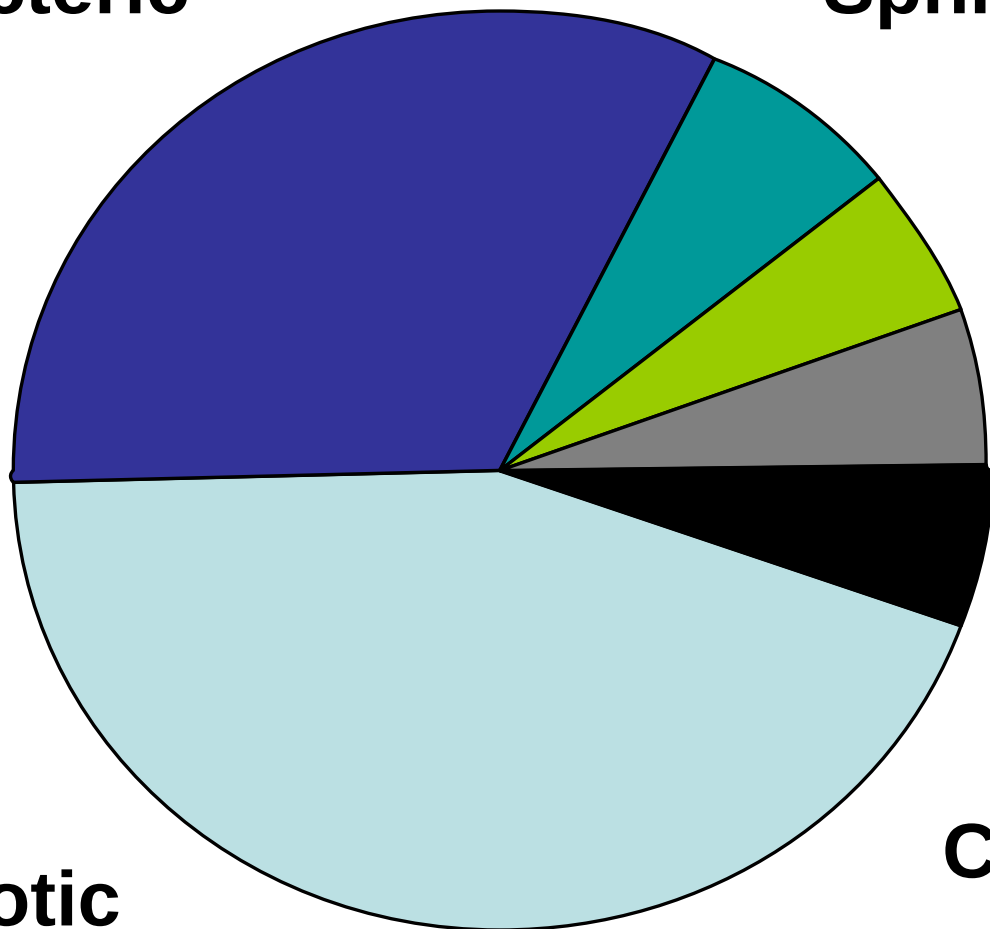

SIEMENS

Kinderradiologie Halle

13.15.34 21.08.02

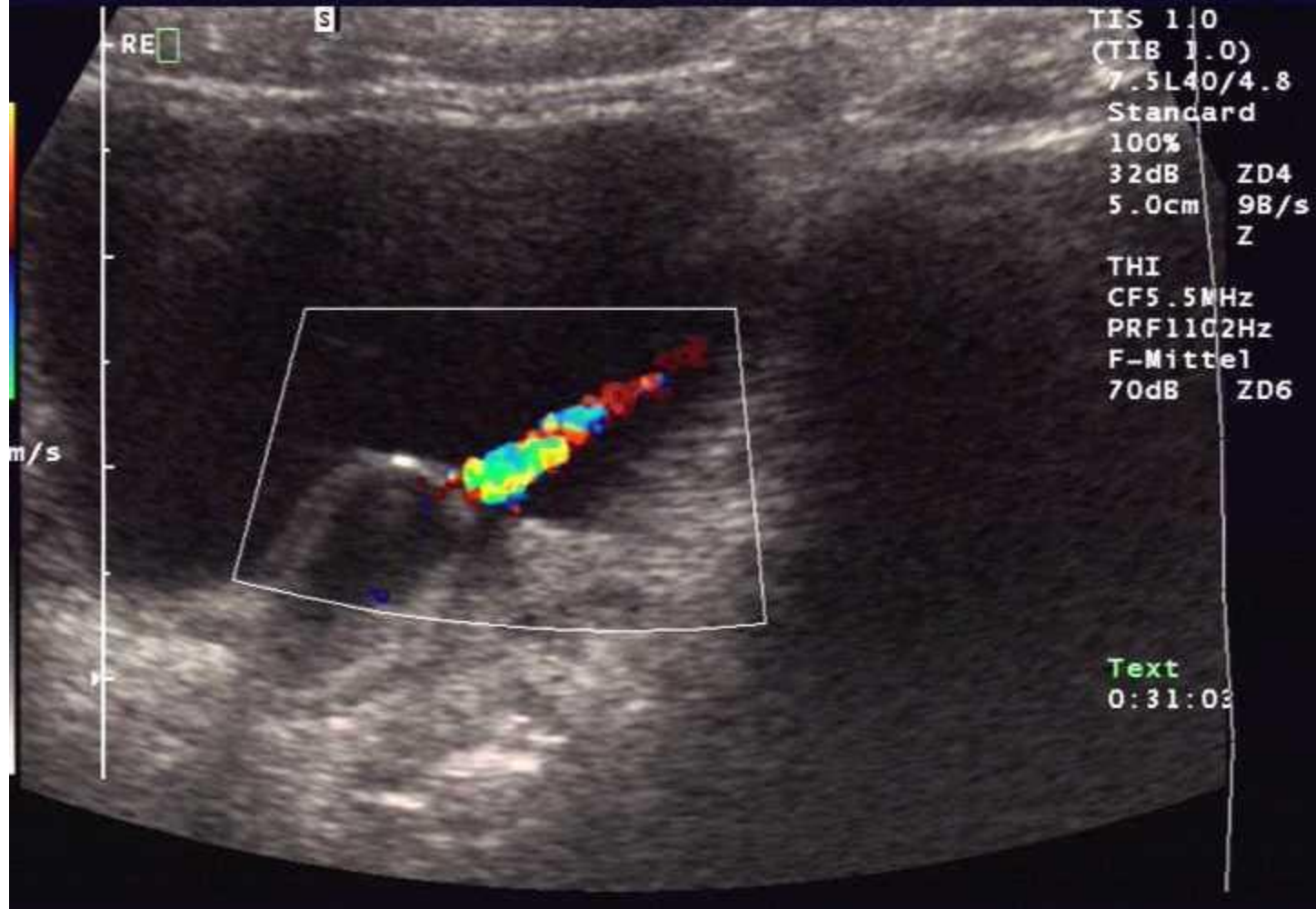

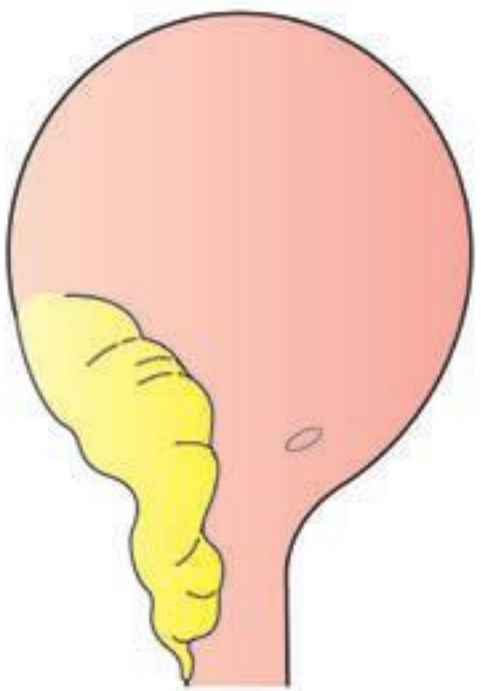

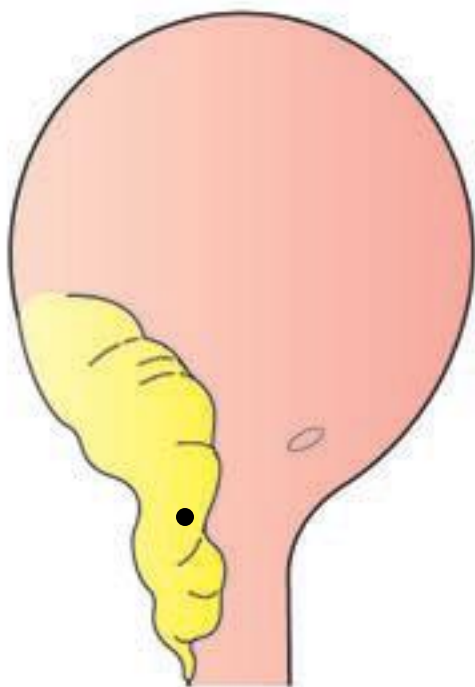

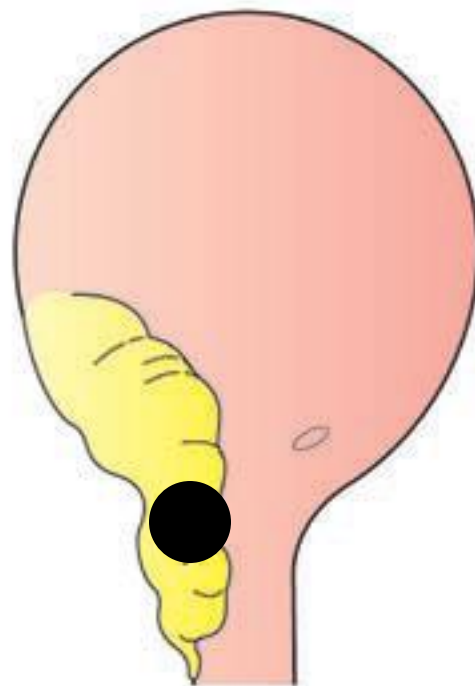

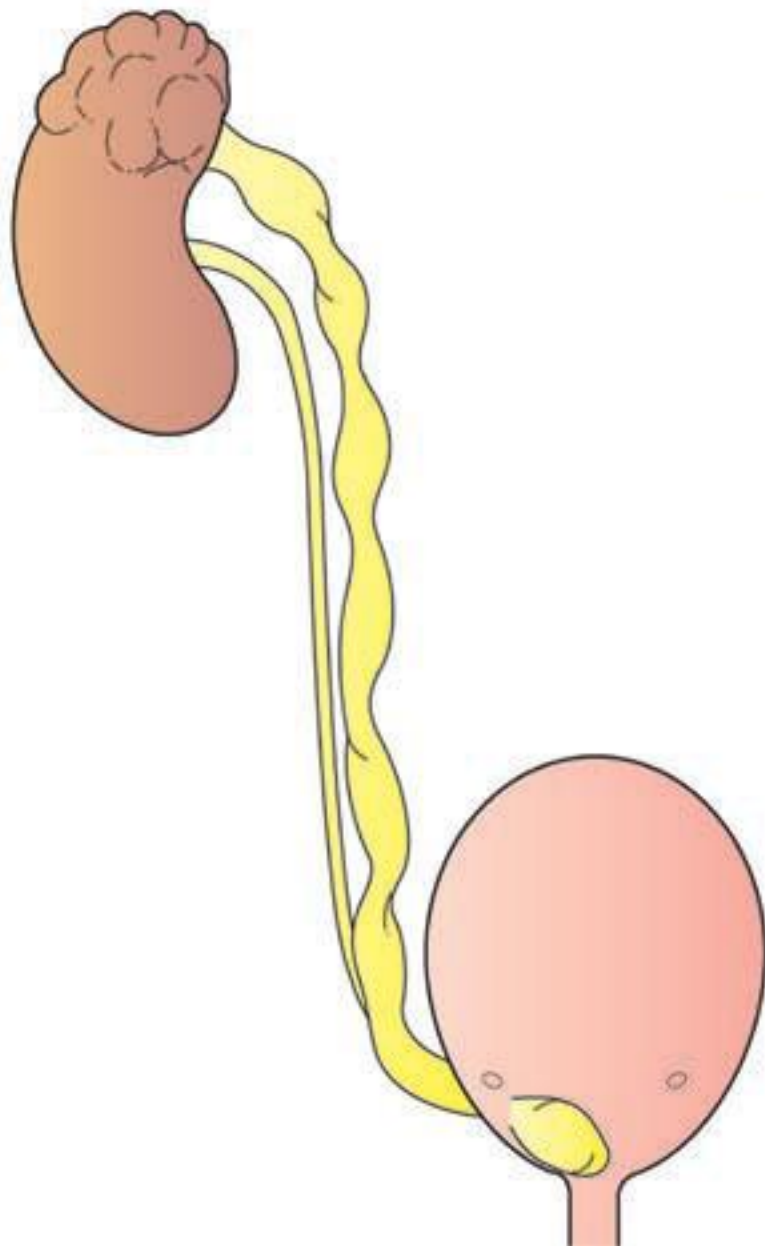

MCUG early filling phase







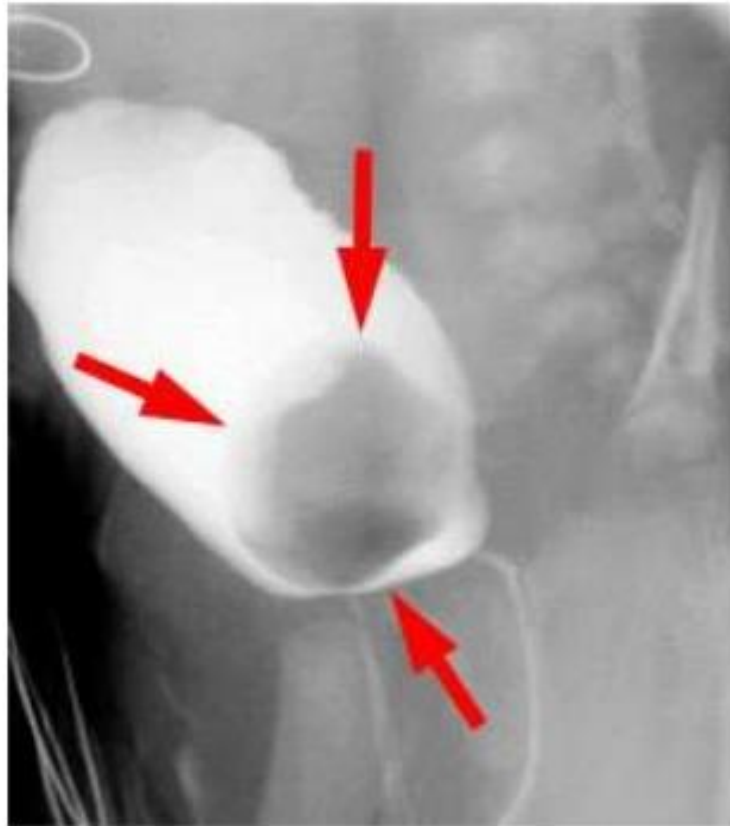

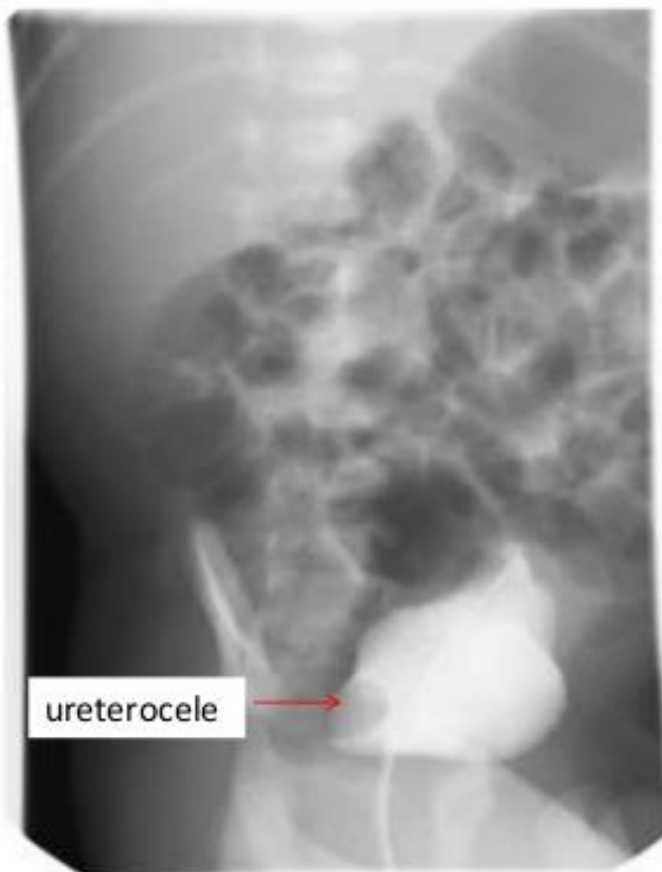

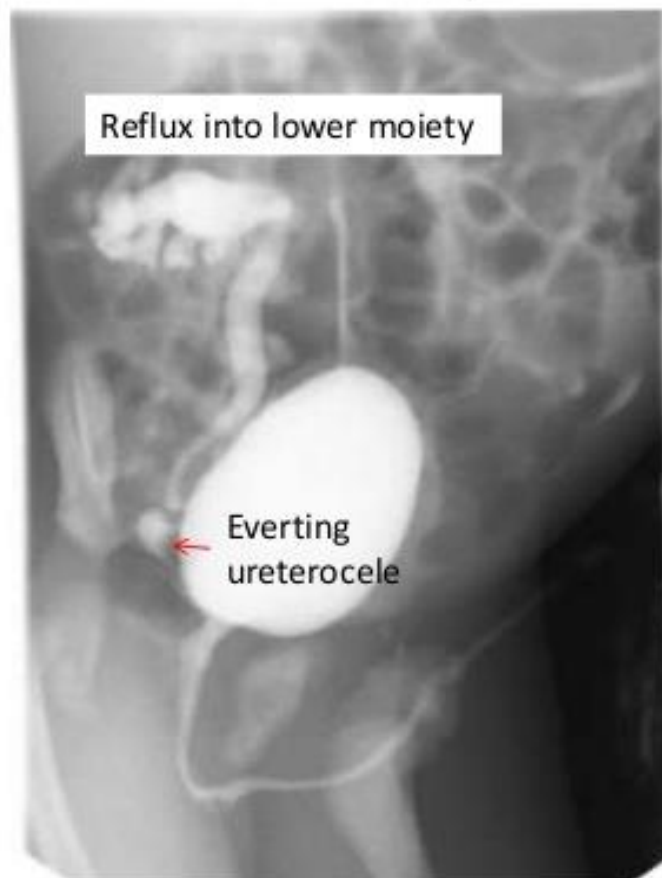

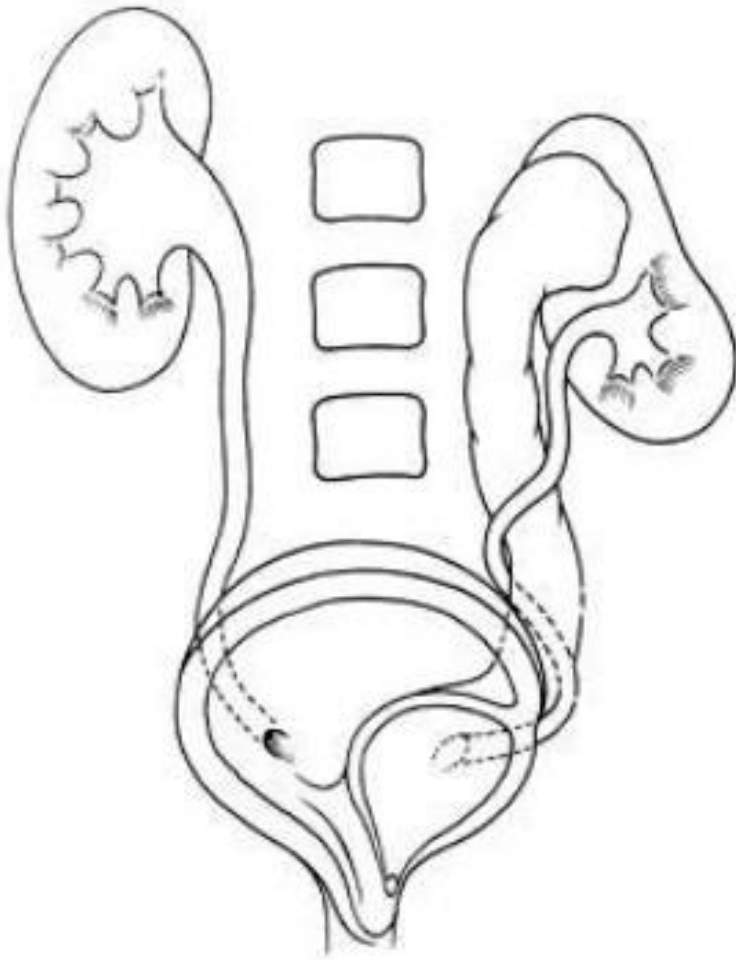

Anatomic



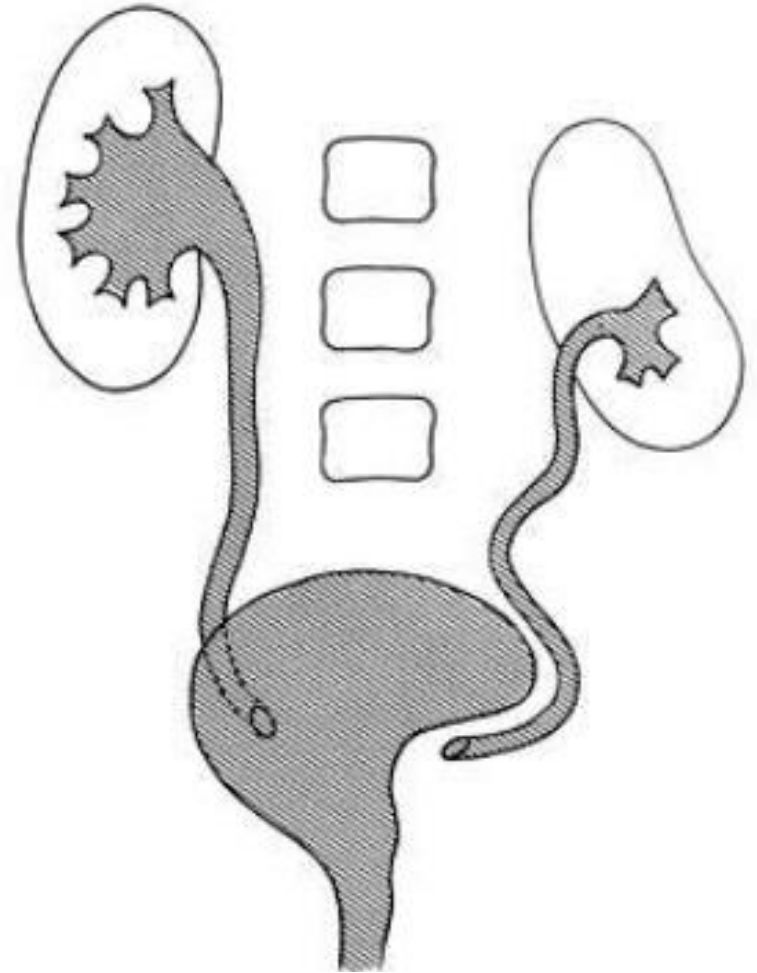

Radiographic

